## **UC Davis**

## **Dermatology Online Journal**

#### **Title**

Pathological complete response to preoperative avelumab treatment in a patient with advanced Merkel cell carcinoma

#### **Permalink**

https://escholarship.org/uc/item/6wj347f5

#### Journal

Dermatology Online Journal, 28(5)

#### **Authors**

Mizuta, Haruki Ogata, Dai Jinnai, Shunichi et al.

#### **Publication Date**

2022

#### DOI

10.5070/D328559252

## **Copyright Information**

Copyright 2022 by the author(s). This work is made available under the terms of a Creative Commons Attribution-NonCommercial-NoDerivatives License, available at <a href="https://creativecommons.org/licenses/by-nc-nd/4.0/">https://creativecommons.org/licenses/by-nc-nd/4.0/</a>

Peer reviewed

# Pathological complete response to preoperative avelumab treatment in a patient with advanced Merkel cell carcinoma

Haruki Mizuta<sup>1,2</sup> MD, Dai Ogata<sup>1</sup> MD PhD, Shunichi Jinnai<sup>1</sup> MD, Kenjiro Namikawa<sup>1</sup> MD PhD, Akira Takahashi<sup>1</sup> MD PhD, Naoya Yamazaki<sup>1</sup> MD PhD

Affiliations: <sup>1</sup>Department of Dermatologic Oncology, National Cancer Center Hospital, Tokyo, Japan, <sup>2</sup>Department of Plastic and Reconstructive Surgery, Graduate School of Medicine Osaka City University, Osaka, Japan

Corresponding Author: Dai Ogata, MD PhD, National Cancer Center Hospital, Department of Dermatologic Oncology, 5-1-1 Tsukiji, Chuo-ku, Tokyo, 104-0045, Japan, Tel: 81-3-3542-2511, Fax: 81-3-3545-3567, E-mail: <a href="mailto:dogata@ncc.go.jp">dogata@ncc.go.jp</a>

Keywords: avelumab, complete response, Merkel cell carcinoma, neoadjuvant

#### To the Editor:

Merkel cell carcinoma (MCC) is an aggressive and rare skin cancer with neuroendocrine features. In patients with advanced MCC, the 5-year overall survival rates have been reported to be 35.4%, and 13.5% for those with nodal and distant metastatic disease, respectively [1]. Recently, avelumab, an anti-PD-L1 inhibitor, was approved for treating advanced MCC and has shown a complete response rate of 13.8% [2]. Herein, we report a patient with advanced MCC of the eyelid in which a pathological complete response to avelumab was confirmed.

A 67-year-old woman visited the clinic complaining of rapidly growing nodules in her lower eyelid. The previous physician had performed a biopsy and diagnosed MCC. Despite two resections, the tumor

**Figure 1** A  $4\times3$ cm subcutaneous tumor on the lower right eyelid.

was not completely removed and recurred rapidly. At the first visit to our hospital, a 4×3cm subcutaneous tumor was observed on the lower right eyelid (**Figure 1**). Lymph nodes in the periauricular and neck areas were swollen, and computed tomography showed that the tumor had invaded the orbit (**Figure 2**). The biopsy specimen showed monotonous small round cells (**Figure 3**). Immunohistochemical staining revealed that the tumor was positive for CK20 and Merkel cell polyomavirus.

The patient initially refused surgery because she was concerned about the poor cosmetic outcome of the surgery and eyelid dysfunction. Therefore, we

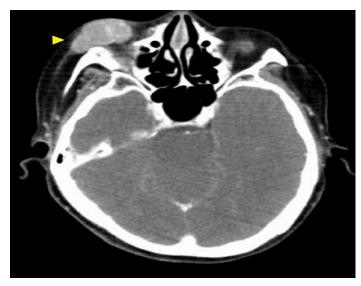

**Figure 2** Computed tomography of the primary tumor invading the orbit (arrowhead).

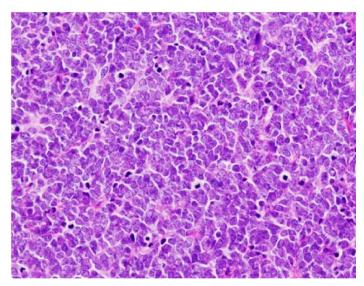

**Figure 3** Pathological findings, H&E staining. The biopsy shows monotonous small round cells with nuclear enlargement and mitosis, 100×.

administered avelumab (10mg/kg every two weeks) to treat the tumor. After the second course of avelumab, the primary tumor and lymph node metastases shrank significantly (**Figure 4**). Then, as the patient opted to undergo surgery instead of continuing avelumab treatment, we performed wide excision and lymph node dissection. Pathologically, there were no viable tumor cells in the whole resected specimen of the primary site and lymph nodes and significant lymphocyte infiltration and macrophage proliferation were present (**Figure 5**). After the operation, we performed 4 cycles of

**Figure 4** Computed tomography of the primary lesion after the second administration of avelumab.

avelumab treatment and the patient was followed up thereafter. Currently, the tumor has not recurred for 20 months.

Conventional chemotherapy for MCC, including platinum-based regimens, etoposide, taxanes, and anthracyclines, either alone or in combinations, results in temporary tumor shrinkage. However, the responses are rarely durable and resistance develops quickly. The median progression-free survival of chemotherapy was only 94 days and the median overall survival was 9.5 months [3]. Conversely, treating naïve MCC patients with avelumab achieved an objective response rate of 62.1%, and 83% of these patients had response durations of at least 6 months [4]. In the present study, after our patient underwent surgery following the second course of avelumab, the resected specimen indicated a pathological complete response with numerous lymphocyte and macrophage infiltrations. It has been reported that the denser the intratumoral infiltration of lymphocytes, the higher the diseasespecific survival rate in various solid tumors [5]. In our case, dense infiltration of lymphocytes was observed and no recurrence of tumor was observed within 20 months after radical resection. Therefore, the pathological response in a neoadjuvant setting could be a surrogate endpoint of improved patient outcomes in the treatment of several cancer types, including melanoma [5].

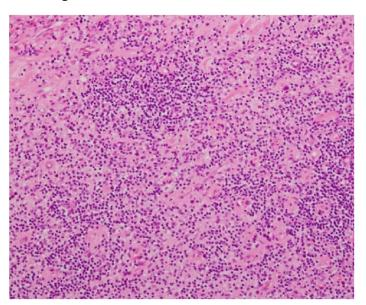

**Figure 5** *H&E* staining: Dense infiltration of lymphocytes and macrophages is evident in the resected specimen, 100×.

In conclusion, neo-adjuvant avelumab therapy for advanced MCC has the potential to reduce tumor burden and likely reduce the extent of surgical resection as well as provide prognostic information.

## **Potential conflicts of interest**

The authors declare no conflicts of interest.

### References

- Harms KL, Healy MA, Nghiem P, et al. Analysis of prognostic factors from 9387 Merkel cell carcinoma cases forms the basis for the new 8th Edition AJCC Staging System. *Ann Surg Oncol*. 2016;23:3564-3571. [PMID: 27198511].
- Kaufman HL, Russell J, Hamid O, et al. Avelumab in patients with chemotherapy-refractory metastatic Merkel cell carcinoma: a multicentre, single-group, open-label, phase 2 trial. *Lancet Oncol*. 2016;17:1374-1385. [PMID: 27592805].
- Iyer JG, Blom A, Doumani R, et al. Response rates and durability of chemotherapy among 62 patients with metastatic Merkel cell

- carcinoma. Cancer Med. 2016;5:2294-2301. [PMID: 27431483].
- 4. D'Angelo SP, Russell J, Lebbé C, et al. Efficacy and safety of first-line avelumab treatment in patients with stage IV metastatic Merkel cell carcinoma: a preplanned interim analysis of a clinical trial. *JAMA Oncol.* 2018;4:e180077. [PMID: 29566106].
- Paulson KG, Iyer JG, Simonson WT, et al. CD8+ lymphocyte intratumoral infiltration as a stage-independent predictor of Merkel cell carcinoma survival: a population-based study. Am J Clin Pathol. 2014;142:452-458. [PMID: 25239411].